

FT Md 2019  
hip 214



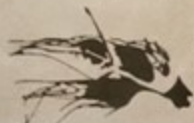

## EQUINE MEDICAL CENTER OF OCALA

7107 West Highway 326 Phone: (352) 873-7830 www.emcOcala.com  
Ocala, Florida 34482 Fax: (352) 873-7700

### RADIOGRAPHIC EXAMINATION CERTIFICATE

Consignor: All-In Name: '17 Istamara X Street Boss Date: May 15, 2019

History: Radiographic examination of carpi, tarsi, fore and hind fetlocks, and stifles.

Provisional Diagnosis: No significant abnormalities identified

#### Interpretation:

Left front fetlock:	No abnormal findings
Right front fetlock:	No abnormal findings
Left hind fetlock:	No abnormal findings
Right hind fetlock:	No abnormal findings
Left knee:	No abnormal findings
Right knee:	No abnormal findings
Left hock:	No abnormal findings
Right hock:	No abnormal findings
Left stifle:	No abnormal findings
Right stifle:	No abnormal findings



Date: 5-17-19

Time: 11:30am

Initial: NAW

Patrick C. Worden, D.V.M.